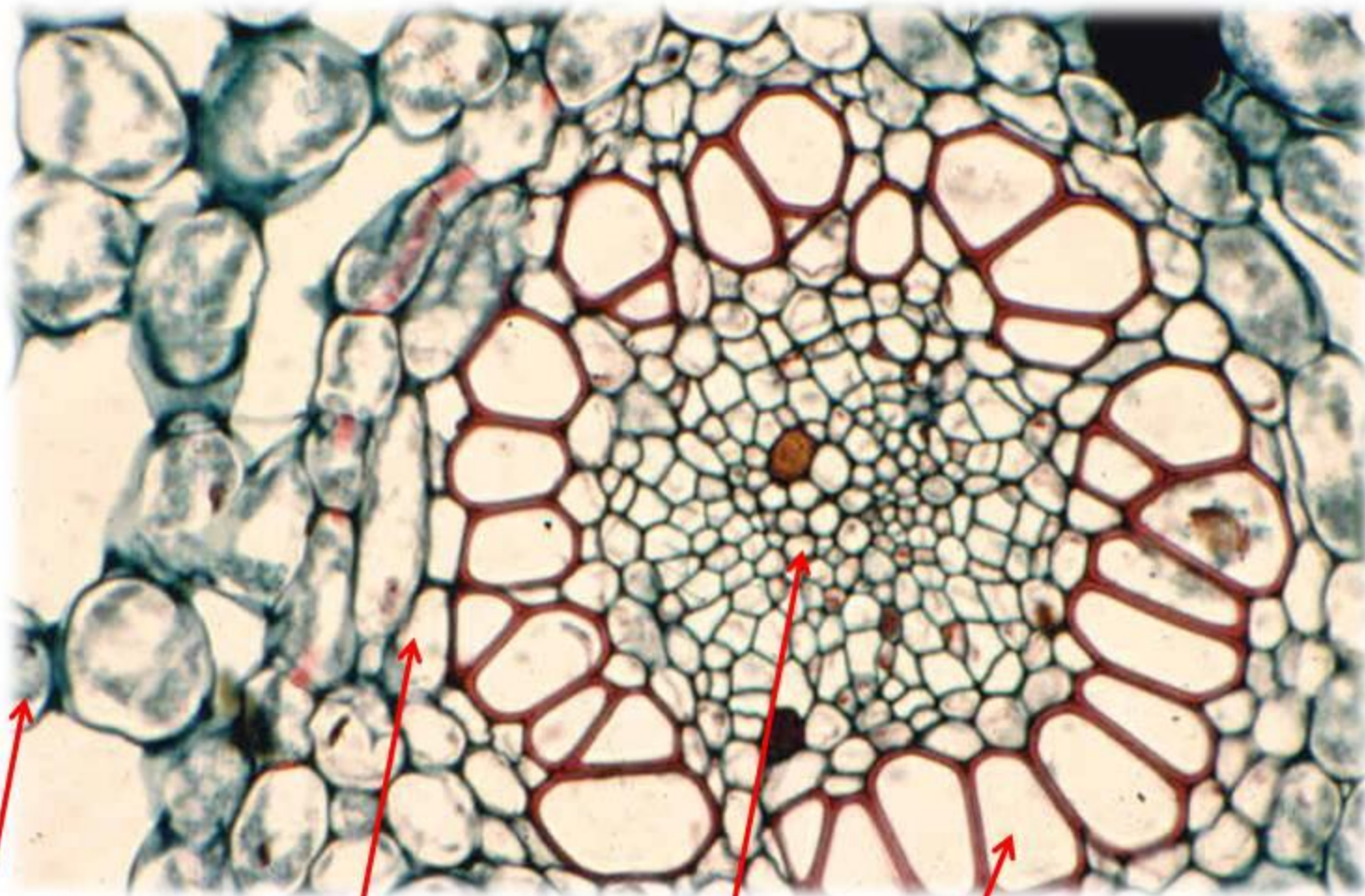




aerenhim
centralnog
cilindra

parenhimska
sara

sitasti
(kribralni)
dio

drveni
(vazalni)
dio

**AMFIVAZALNI
PROVODNI
SNOPIĆ**



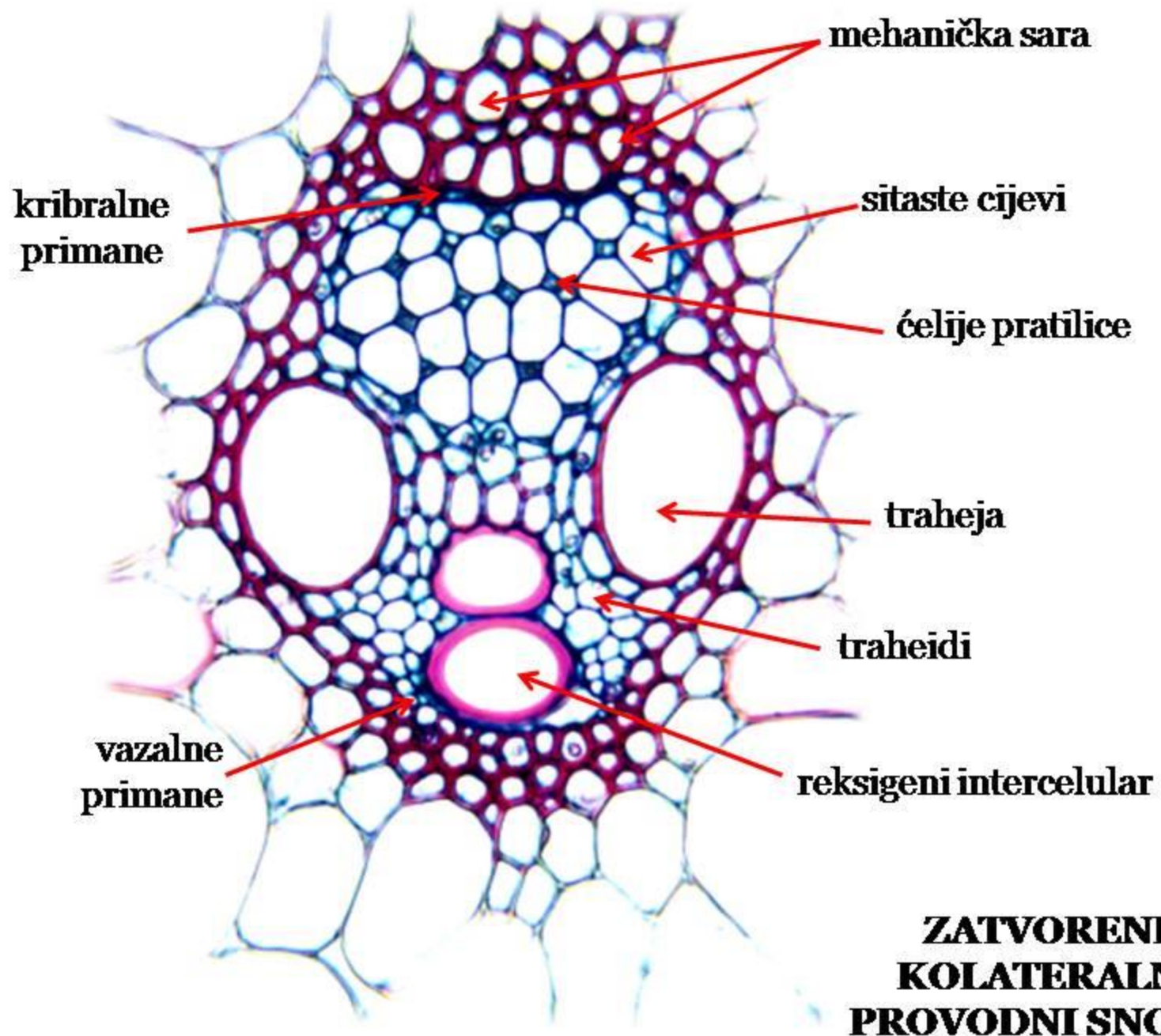

**OTVORENI
KOLATERALNI
PROVODNI
SNOPIĆ**



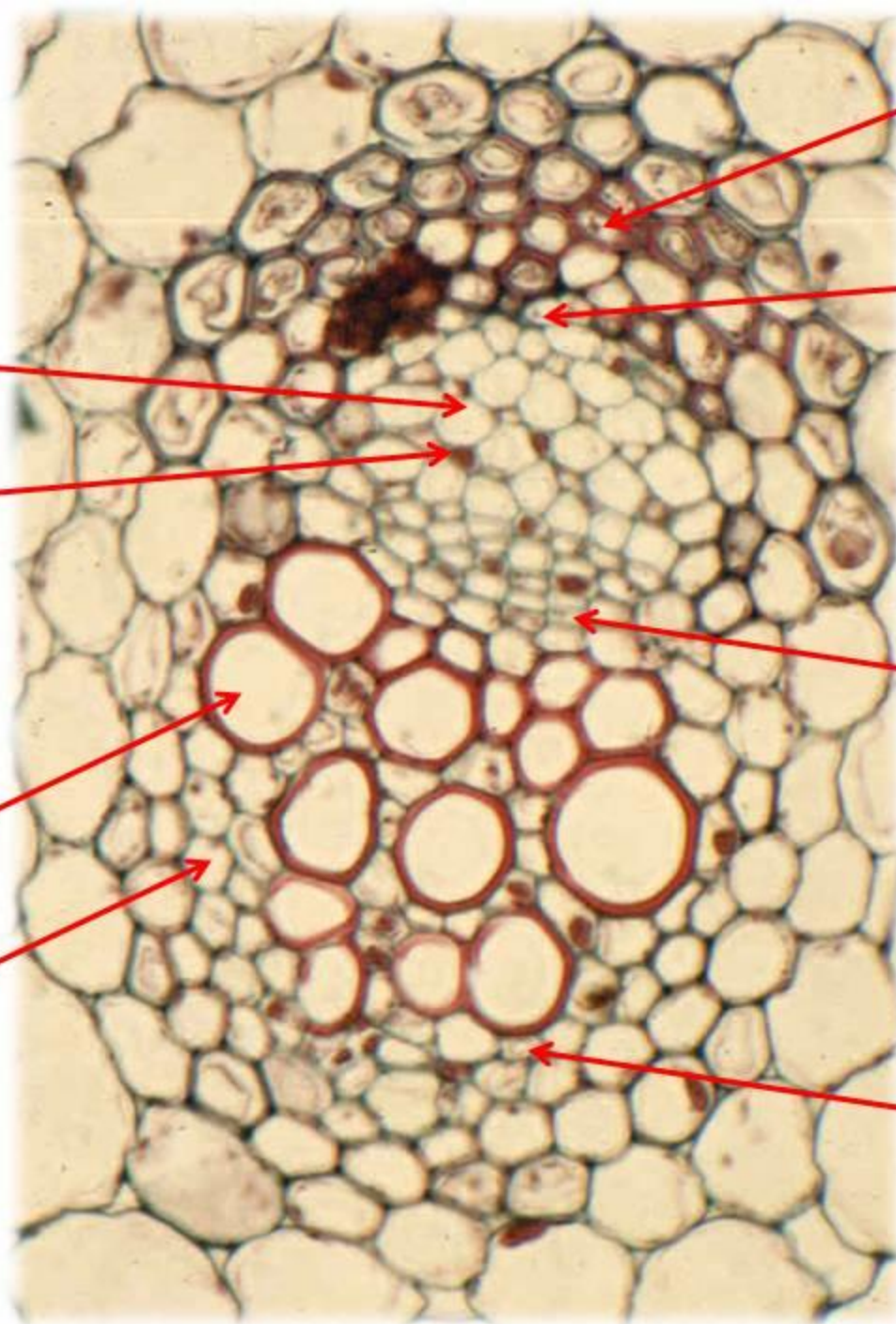

mehanička sara

kribralne primane

sitaste cijevi

ćelije pratilece

kambijum

traheja

traheid

vazalne primane